

**AUSTRALASIAN COLLEGE FOR EMERGENCY MEDICINE
FELLOWSHIP EXAMINATION
11 AUGUST 2010 - PART C**

Question 7

A 60 year old woman presents with a one day history of fever and right arm discomfort.

Her observations are:

HR	95	/min	
BP	120/75	mmHg	supine
Temperature	38.5	°C	

Describe and interpret her photograph (100%)

**AUSTRALASIAN COLLEGE FOR EMERGENCY MEDICINE
FELLOWSHIP EXAMINATION
11 AUGUST 2010 - PART C**

Question 7 Photograph



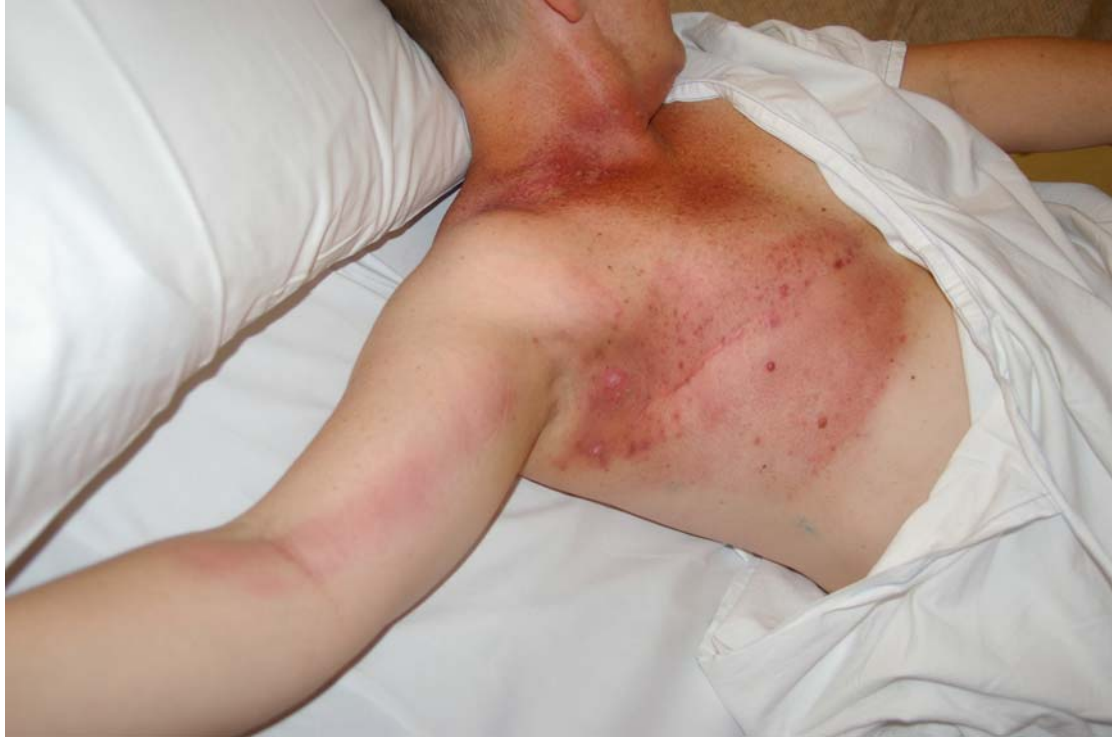

**AUSTRALASIAN COLLEGE FOR EMERGENCY MEDICINE
FELLOWSHIP EXAMINATION
11 AUGUST 2010 - PART C**

Question 8

An 82 year old man, who lives alone, presents to the emergency department following being found collapsed at home. He says he takes tablets for his heart but cannot recall their names.

Describe and interpret his ECG

(100%)

**AUSTRALASIAN COLLEGE FOR EMERGENCY MEDICINE
FELLOWSHIP EXAMINATION
11 AUGUST 2010 - PART C**

Question 8. ECG

